KOLAGANI RAMBABU 29/11/2020 10:32:08

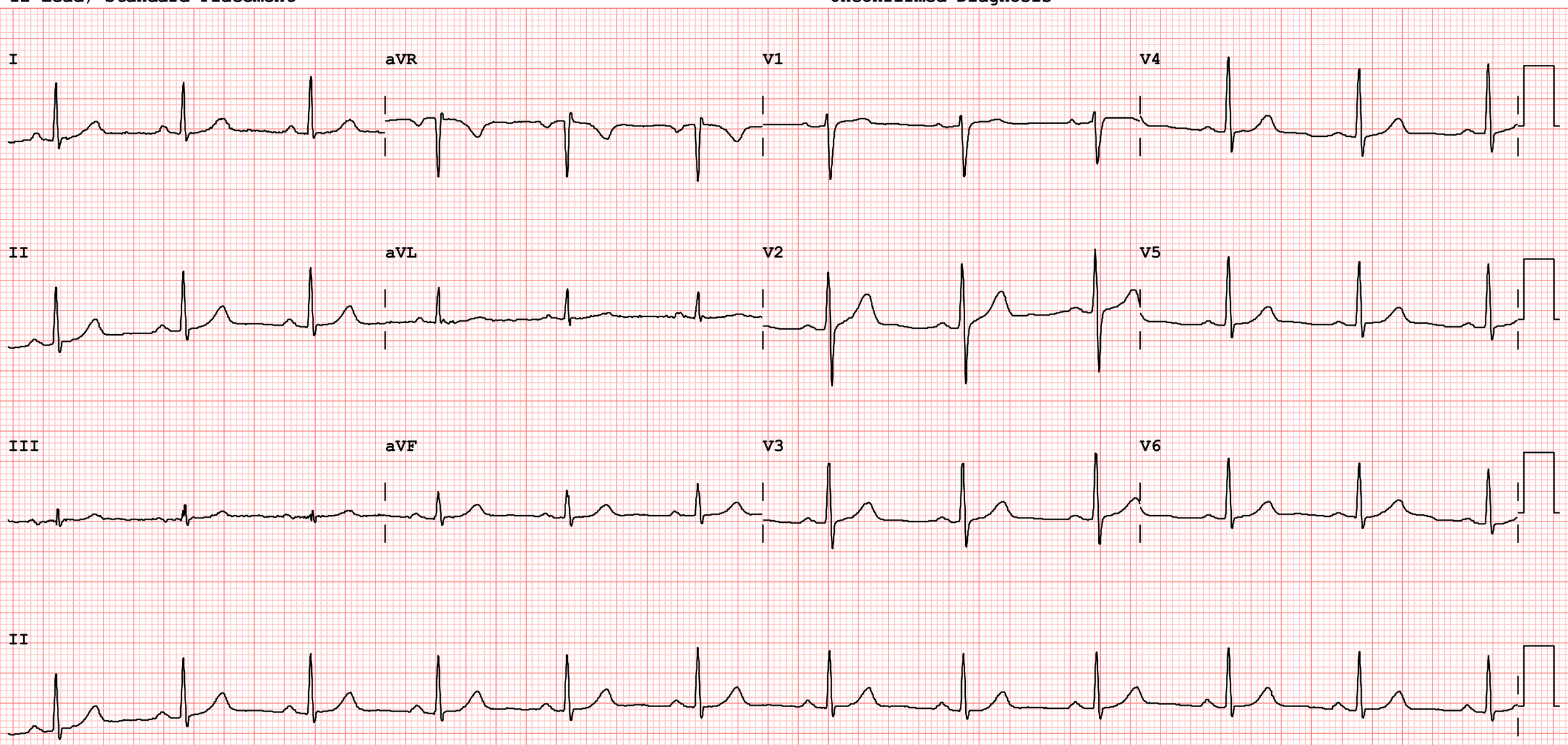
43 Years Male SRINIVASA HEART CENTRE,HNK,WGL.

Rate	69	. SINUS RHYTHM	normal P axis, V-rate 50- 99
RR	870	. ABNORMAL R-WAVE PROGRESSION, EARLY TRANSITION	QRS area>0 in V2
PR	154		
QRSD	83		
QT	376		
QTcB	403		
QTcF	394		
--AXIS--			
P	31		
QRS	28		
T	44		

- OTHERWISE NORMAL ECG -

12 Lead; Standard Placement

Unconfirmed Diagnosis



Device: Speed: 25 mm/sec Limb: 10 mm/mV Chest: 10.0 mm/mV F 60~ 0.15-150 Hz 100B CL P?